Clinical Quiz

An Uncommon Cause of Headache

Dodul Mondal, Manisha Jana, Pramod Kumar Julka, and Sudheer Kumar Arava

Received: 8 Jul 2013 / Accepted: 11 Aug 2013 © OMSB, 2013

A 45 year old male presented with chronic headache for the last six months, with recent aggravation. The headache was holocranial in nature and not associated with vomiting, aura or any other neurological complaints.

On examination, he had no neurological deficit. Contrast enhanced Magnetic Resonance Imaging (MRI), was performed which revealed features suggestive of intraventricular neurocytoma with intraventricular hemorrhage (Figs. 1-3). He underwent gross total excision of tumor after frontal craniotomy and through anterior transcallosal approach. Histopathology suggested a diagnosis of neurocytoma WHO grade II.

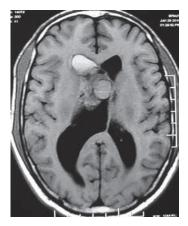

Figure 1a: Axial T1 weighted image of the brain revealed a mass lesion in right lateral ventricle with heterogeneous signal intensity and hyperintensity in the frontal horn of right lateral ventricle suggesting intraventricular hemorrhage.

Questions

- 1. What is the imaging diagnosis?
- 2. What are the differential diagnoses?

Answers on page 372

Manisha Jana 🔀

Department of Radiology, All India Institute of Medical Sciences, Ansari Nagar, New Delhi, India-110029. **E-mail:** manishajana@gmail.com

Dodul Mondal, Pramod Kumar Julka

Department of Radiation Oncology, All India Institute of Medical Sciences, Ansari Nagar, New Delhi, India-110029.

Sudheer Kumar Arava

Department of Pathology, All India Institute of Medical Sciences, Ansari Nagar, New Delhi, India-110029.

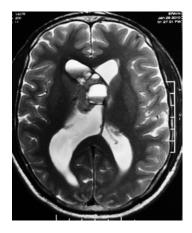

Figure 1b: Axial T2 weighted MR image reveals heterogeneous hyperintense signal intensity of the mass lesion.

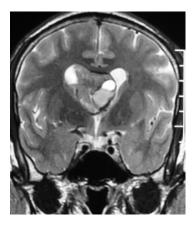

Figure 2: Coronal T2 Weighted MR image reveals the mass lesion to be located in the frontal horn of right lateral ventricle and typical contralateral displacement of the septum pellucidum.

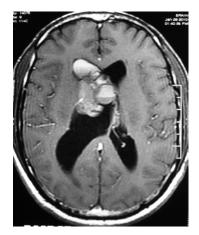

Figure 3: Axial T1 weighted contrast enhanced MR image of the brain revealed heterogeneous enhancement of the mass lesion.

Coman Medical Specialty Board

Answers

- 1. Imaging diagnosis points towards central neurocytoma.
- 2. The differential diagnoses on imaging include intraventricular meningioma ependymoma. Misdiagnosis of this lesion as oligodendroglioma on histopathology and as meningioma, ependymoma, oligodendrog lioma, and choriod plexus papilloma on imaging. Diagnosis is suggested by the imaging findings and confirmed on histophatology. (Fig. 4)

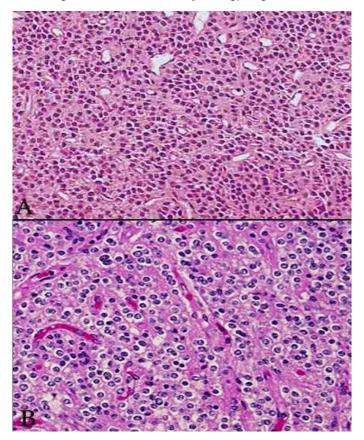

Figure 4: Photomicrography of central neurocytoma. (a) Tumor shows numerous round nuclei with finely speckled nuclear chromatin arranged in a diffuse pattern. These cells have indistinct cell borders with fibrillary and vascularized matrix (H&E, ×10). (b) On higher magnification neoplastic cells with perinuclear halo are seen focally, resembling oligodendroglia like appearance. There is minimal nuclear pleomorphism and mitosis with endocrine like vascularization.(H&E, ×20).

Discussion

Hassoun et al. first coined the term 'intraventricular neurocytoma' to describe a benign primary brain tumor usually affecting young adults and most commonly seen in the lateral and the third ventricles.1 Various other nomenclatures including differentiated neuroblastoma and intraventricular neuroblastoma have been used to describe this entity. They are very rare central nervous system (CNS) tumors of neuronal origin. In adults, it represents almost half of supratentorial intraventricular tumors, but overall, it constitutes less than 1% of all CNS tumors.² Misdiagnosis of this lesion on histopathology as oligodendroglioma and on imaging as meningioma, ependymoma, oligodendroglioma, choroid plexus papilloma have been reported.

The usual clinical presentation of these tumors is with features of increased intracranial tension. On computed tomography, they appear as heterogeneous masses located in the lateral ventricle with broad base towards the septum pellucidum. Sometimes the tumor may extend into the opposite lateral ventricle or remain confined to one ventricle causing bulging of the septum pellucidum.³ On computed tomogram (CT) and MRI, areas of calcification are commonly seen but rarely, areas of hemorrhage can also be appreciated. These lesions are benign; however, in some cases, intraventricular dissemination can occur. MR spectroscopy can show a characteristic peak at 3.55 ppm (due to Glycine) and elevated choline at 3.2 ppm which can help in diagnosis.⁴

The treatment for these lesions is total excision. Prognosis is usually good, with few cases of recurrence which in some series showed recurrence in almost one third of patients.^{5,6} Adjuvant radiation therapy (RT) may be required in cases of inadequate removal or recurrence and postoperative RT is associated with significantly better local control of the disease.⁶ However, the extent of resection may not be correlated with local recurrence. Mitotic index <3 and the typical nature of the tumor are associated with better overall survival and good prognosis.⁶

References

- 1. Hassoun J, Gambarelli D, Grisoli F, Pellet W, Salamon G, Pellissier JF, et al. Central neurocytoma: an electron microscopic study of two cases. Acta Neuropathol (Ber) 1982;56:151-156.
- 2. Hassoun J, Söylemezoglu F, Gambarelli D, Figarella-Branger D, von Ammon K, Kleihues P. Central neurocytoma: a synopsis of clinical and histological features. Brain Pathol 1993 Jul;3(3):297-306.
- 3. Zhang D, Wen L, Henning TD, Feng X-Y, Zhang Y-L, Zou L-G, et al. Central neurocytoma: clinical, pathological and neuroradiological findings. Clin Radiol 2006 Apr;61(4):348-357.
- Yeh IB, Xu M, Ng WH, Ye J, Yang D, Lim CC. Central neurocytoma: typical magnetic resonance spectroscopy findings and atypical ventricular dissemination. Magn Reson Imaging 2008 Jan;26(1):59-64.
- Chen C-L, Shen C-C, Wang J, Lu C-H, Lee H-T. Central neurocytoma: a 5. clinical, radiological and pathological study of nine cases. Clin Neurol Neurosurg 2008 Feb;110(2):129-136.
- 6. Leenstra JL, Rodriguez FJ, Frechette CM, Giannini C, Stafford SL, Pollock BE, et al. Central neurocytoma: management recommendations based on a 35-year experience. Int J Radiat Oncol Biol Phys 2007 Mar;67(4):1145-1154.